

Case ALHYDRAN: Actinic keratosis

1. Case study description

patient age	72 years
gender	male
diagnosis	actinic keratosis
treatment	patient had 2 actinic keratosis on the scalp both lesions were treated with 2 cycles of liquid nitrogen spray treatment
therapy after care	ALHYDRAN cream twice daily for 14 days

2. Evolution of the wound



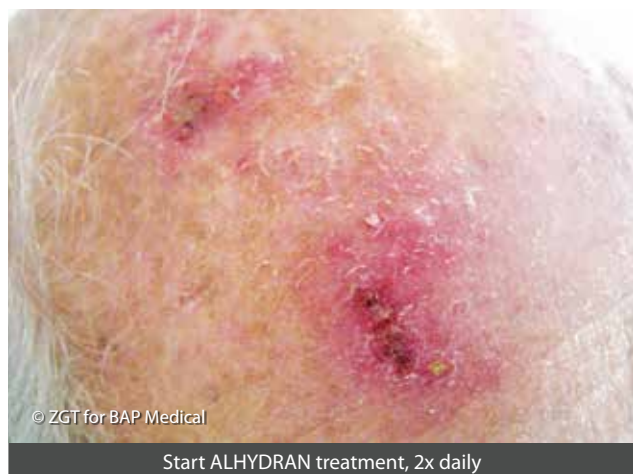

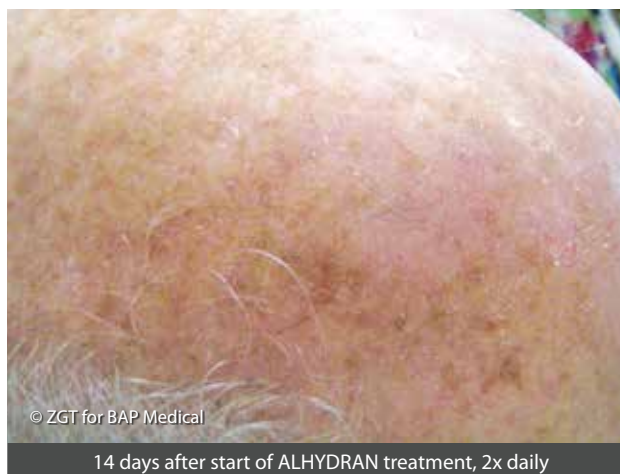

3. Conclusions medical team

- The treated skin areas closed after 14 days, leaving no scar formation or hypopigmentation
- ALHYDRAN is easy to use and has no local side effects
- ALHYDRAN can be used as an alternative for fusidinic acid cream
- In contrast to fusidinic acid, ALHYDRAN does not cause bacterial resistance
- ALHYDRAN cream proved to heal wounds rapidly

4. Patient experience

- Easy in use
- No skin irritation or other side effects
- Fast clinical results, within a few days

Case study: Dr D. Njoo, dermatologist, Hospital Group Twente, Hengelo (Ov.), the Netherlands