

# Case ALHYDRAN: Erosive skin

## 1. Case study description

patient age	70 years
gender	male
diagnosis	actinic keratosis (skin cancer)
treatment	3 weeks twice daily application of 5-Fluorouracil
therapy after care	after 3 weeks start ALHYDRAN

## 2. Evolution of the skin



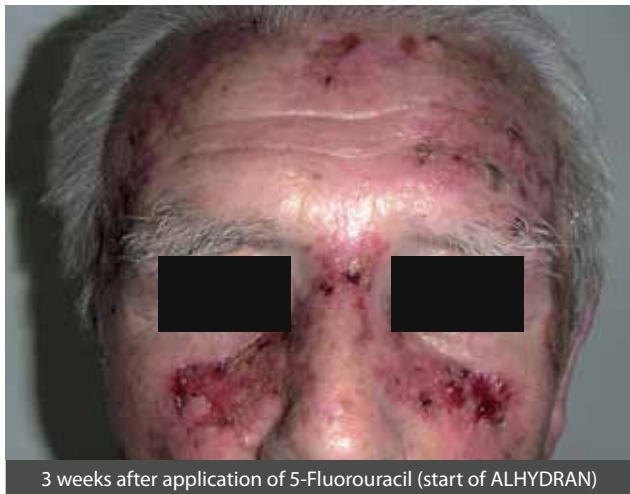

3 weeks after application of 5-Fluorouracil (start of ALHYDRAN)



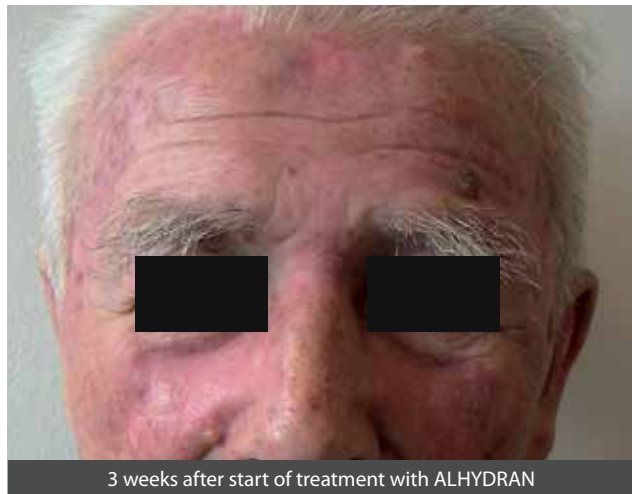

3 weeks after start of treatment with ALHYDRAN

## 3. Conclusions medical team

- ALHYDRAN is easy to apply to mildly erosive skin
- ALHYDRAN is a pleasant alternative to fusidic acid cream
- ALHYDRAN does not entail a risk of bacterial resistance, unlike fusidic acid cream
- ALHYDRAN keeps the skin slightly oily and hydrated
- ALHYDRAN also promotes wound healing

## 4. Patient experience

- ALHYDRAN is easy to apply
- Nice to use, does not sting
- Noticeable result in just a couple of days
- ALHYDRAN also works well on grazes

Case study: Dr D. Njoo, dermatologist, Hospital Group Twente, Hengelo (Ov.), the Netherlands